**Effettuare il login con la propria username e la propria password …..**
**(uno personalizzato per ogni centro partecipante)**

File  Modifica  Visualizza  Preferiti  Strumenti  ?

Indietro  •  Cerca  Preferiti

Indirizzo  https://telepathologyextra/welcome.php

# Azienda Ulss 18
## Local Health Care Authority - Rovigo

aperio

Welcome **Dr. Enzo Bianchini**

| Cases | Specimens | Digital Slides | Analysis | Administrative | Help | Font Size | Log off |

All Cases (As List)
All Cases (As Folders)
Search Cases
Add Cases

## Cases

- List all Cases
- View all Cases As Folders
- Search all Cases
- Add new Cases

## Specimens

- List all Specimens
- View all Specimens As Folders
- Search all Specimens
- Add new Specimens

## Digital Slides

- List all Digital Slides
- View all Digital Slides As Folders
- List ScanScope Slides
- List ScanScope Slides (Past Day)
- List ScanScope Slides (Past Week)
- List ScanScope Slides (Past Month)
- Search all Digital Slides
- Add new Digital Slides

Aziende ULSS18 - 19
Local Health Care Authority - Rovigo - Adria
Department of Surgical Pathology

https://telepathologyextra/SearchCriteria.php?TableName=Case

# Azienda Ulss 18
## Local Health Care Authority - Rovigo

Welcome **Dr.ssa Paola Rossi**                                Cases        Specimens        Digital Slides

## Search For Cases

⊞ Use Case Fields

⊟ Data Group:    contains ▼        Screening_Veneto_colon

⊞ Use Specimen Fields

⊞ Use Slide Fields

Search   Reset   Clear

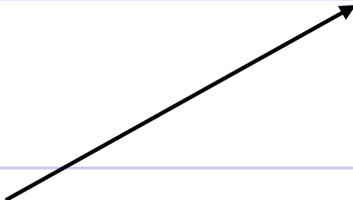

# Azienda Ulss 18
*Local Health Care Authority - Rovigo*

Welcome **Dr.ssa Paola Rossi**

Cases     Specimens     Digital Slides     Analysis

## Cases

Open Data | **New** | Export Data

**Attenzione all'anno di riferimento:**

**2016**

Cliccare sul simbolo giallo
(apre il caso)

| | | Patient ID ↑ | ...ician Name | Physician Phone | Final Diagnosis | Date Reported |
|---|---|---|---|---|---|---|
| ☐ | | Caso 01 - Istologia Colon | | | | |
| ☐ | | Caso 02 - Istologia Colon - 2011 | | | | |
| ☐ | | Caso 03 - Istologia Colon - 2011 | | | | |
| ☐ | | Caso 04 - Istologia Colon - 2011 | | | | |
| ☐ | | Caso 05 - Istologia Colon - 2011 | | | | |
| ☐ | | Caso 06 - Istologia Colon - 2011 | | | | |
| ☐ | | Caso 07 - Istologia Colon - 2011 | | | | |
| ☐ | | Caso 08 - Istologia Colon - 2011 | | | | |
| ☐ | | Caso 09 - Istologia Colon - 2011 | | | | |
| ☐ | | Caso 10 - Istologia Colon - 2011 | | | | |
| ☐ | | Caso 11 - Istologia Colon - 2011 | | | | |
| ☐ | | Caso 12 - Istologia Colon - 2011 | | | | |
| ☐ | | Caso 13 - Istologia Colon - 2011 | | | | |
| ☐ | | Caso 14 - Istologia Colon - 2011 | | | | |
| ☐ | | Caso 15 - Istologia Colon - 2011 | | | | |
| ☐ | | Caso 16 - Istologia Colon - 2011 | | | | |
| ☐ | | Caso 17 - Istologia Colon - 2011 | | | | |
| ☐ | | Caso 18 - Istologia Colon - 2011 | | | | |

# Azienda Ulss 18
## Local Health Care Authority - Rovigo

Welcome **Dr.ssa Paola Rossi**                                Cases        Specimens        Digital Slides        Analysis

## Case Information

**Patient ID:** Caso 01 - Istologia Colon - 2011

**Name:**

**DOB:** yyyy-mm-dd

**Gender:**

**Ethnicity:**

**Hospital:**

**Physician Name:**

**Physician Phone:**

**Clinical History:**

**Final Diagnosis:**

**Summary:**

**Comment:** Sesso femminile. Polipo sessile esteso per cm 2 nel retto, a cm 10 dal margine anale.
**Date Reported:** yyyy-mm-dd

**Status:**

**Age:** 70 anni

**Slide Seminar:**

**Customer:**

**Data Group:** Screening_Veneto_colon

Caso n°1: notizie cliniche e relativo vetrino digitale

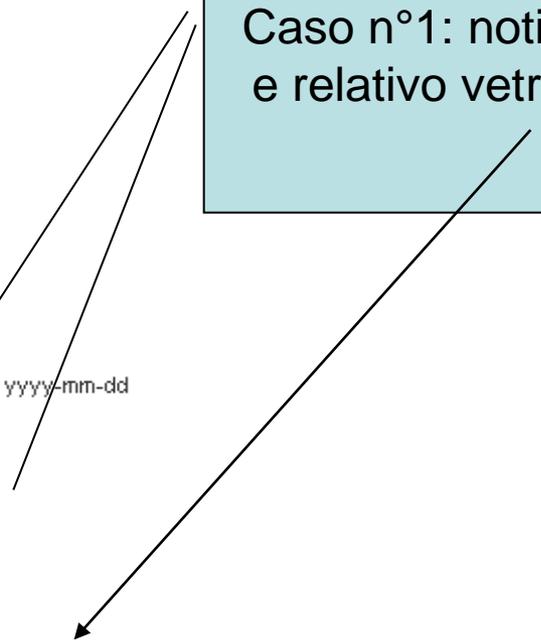

## Case Documents

    Add Document

## Case Report

    -- Select Template --    Generate Report

Back to Case List    Next Search Result >

## Case Specimens

    **Add New Specimen** | **Add Existing Specimen** | **Remove Specimen**
    Open Specimen
    **Accession Number:**
    **Procedure:**
    **Body Site:**
    **Collected Date:**
    **Received Date:**
    **Released Date:**
    **Specimen Received:**
    **Gross Description:**
    **Microscopic Description:**
    **Storage Location:**
    **Comment:**
    **Status:**
    **Hospital Accession Number:**
    **External Specimen Id:**
    **Time of biopsy after transplantation:**

### Specimen Gross Images

    Add Image

### Specimen Documents

    Add Document

## Specimen Digital Slides

    View Images | Open Data | Analyze | Remove | Export | **Add New Slide** | **Add Existing Slide**

| | Thumbnails | Slide | Block ID | Data Group | Description | Stain | File Location |
|---|---|---|---|---|---|---|---|
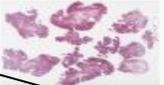

| ☐ | | | | Screening_Veneto_colon | | | E:\images\ScreeningVenetoColor |

Cliccare per aprire immagine digitale

Aziende ULSS18 - 19
al Health Care Authority - Rovigo - Adria
Department of Surgical Pathology

# Azienda Ulss 18
## Local Health Care Authority - Rovigo

| Welcome Dr.ssa Paola Rossi | Cases | Specimens | Digital Slides | Analysis | Administrative | Help | Font Size |

## All Cases where Data Group contains screening_Veneto_ colon

Open Data | New | Export Data                                                                                      Page 1 ▼  of 10 (277

| | | Patient ID | Name | DOB | Gender | Ethnicity | Hospital | Physician Name | Physician Phone | Final Diagnosis | Date Reported | Status | Data Group | Age | Slide |
|---|---|---|---|---|---|---|---|---|---|---|---|---|---|---|---|
| ☐ | 📒 | | | | | | | | | | | | Screening_Veneto_cervice | 54 anni | |
| ☐ | 📒 | Caso speciale 01 -Colon 2016 | | | | | | | | | | | cervice | 26 anni | |
| ☐ | 📒 | Caso speciale 04 – cervice – 2013 | | | | | | | | | | | cervice | 39 anni | |
| ☐ | 📒 | Caso speciale 03 – cervice – 2013 | | | | | | | | | | | cervice | 24 anni | |
| ☐ | 📒 | Caso speciale 02 – cervice – 2013 | | | | | | | | | | | cervice | 59 anni | |
| ☐ | 📒 | Caso speciale 01 – cervice – 2013 | | | | | | | | | | | cervice | 39 anni | |
| ☐ | 📒 | Caso 30 - Pap-Test - 2013 | | | | | | | | | | | cervice | 41 anni | |
| ☐ | 📒 | Caso 29 - Pap-Test - 2013 | | | | | | | | | | | cervice | 39 anni | |
| ☐ | 📒 | Caso 28 - Pap-Test - 2013 | | | | | | | | | | | Screening_Veneto_cervice | | |
| ☐ | 📒 | Caso 27 - Pap-Test - 2013 | | | | | | | | | | | Screening_Veneto_cervice | 40 anni | |
| ☐ | 📒 | Caso 26 - Pap-Test - 2013 | | | | | | | | | | | Screening_Veneto_cervice | 42 anni | |
| ☐ | 📒 | Caso 25 - Pap-Test - 2013 | | | | | | | | | | | Screening_Veneto_cervice | 57 anni | |
| ☐ | 📒 | Caso 24 - Pap-Test - 2013 | | | | | | | | | | | Screening_Veneto_cervice | 32 anni | |
| ☐ | 📒 | Caso 23 - Pap-Test - 2013 | | | | | | | | | | | Screening_Veneto_cervice | 44 anni | |
| ☐ | 📒 | Caso 22 - Pap-Test - 2013 | | | | | | | | | | | Screening_Veneto_cervice | 26 anni | |
| ☐ | 📒 | Caso 21 - Pap-Test - 2013 | | | | | | | | | | | Screening_Veneto_cervice | 40 anni | |
| ☐ | 📒 | Caso 20 - Pap-Test - 2013 | | | | | | | | | | | Screening_Veneto_cervice | | |
| ☐ | 📒 | Caso 19 - Pap-Test - 2013 | | | | | | | | | | | Screening_Veneto_cervice | 49 anni | |

Casi speciali – colon - 2016

Cliccare sul simbolo giallo per aprire il caso